# Clinical and Radiographic Analysis of the CEMENTFREE® Uncemented Hip Stem of National Manufacture. Short-Term Results

# Carlos A. Vega, Matías Sued, Favio Moruno Cossio, Gustavo Balderrama Uriona. Fernanda Vergara, Esteban Garavano, Wilmer Jimenez Rios, Alnner Mazzeneth Contreras

\*Orthopedics and Traumatology Service, Hospital Zonal General de Agudos "Dr. Carlos Bocalandro", Loma Hermosa, Buenos Aires, Argentina

\*\*Hip Sector, Orthopedics and Traumatology Service, Hospital Central de San Isidro "Dr. Melchor Á. Posse", Buenos Aires, Argentina

#### ABSTRACT

Introduction: The stability of the femoral component and its resistance to subsidence are critical factors to achieve correct osseointegration and subsequent clinical success in cementless total hip arthroplasty. Few studies have evaluated the results of nationally manufactured stems, even in the short and medium term. Our objective is to clinically and radiologically analyze patients undergoing a total hip replacement with a nationally manufactured femoral component (Cementfree® stem). Materials and Methods: We carried out a retrospective study on patients who had undergone a total hip replacement with the Cementfree® stem between January 2015 and August 2020 by the same surgeon and at the same institution. Results: 46 uncemented stems were implanted in 42 patients with an age range between 60 and 81 years. The average follow-up was 3 years, with a minimum of 1 year and a maximum of 5 years. There was an evident improvement in the *Harris Hip Score* (an average of 47 preoperatively vs. 93 after surgery). The revision of the stem for aseptic loosening, in the Kaplan Meier analysis, demonstrated a 100% survival rate at 5 years. Conclusion: According to the results obtained in this research, hip arthroplasty with the nationally manufactured Cementfree® stem has proven to be an option comparable to other imported stems in terms of short-term clinical and radiographic outcomes. An evaluation of the outcomes in the medium and long term is pending.

Keywords: Arthroplasty; cementless prosthesis; metaphyseal fixation; osseointegration. Level of Evidence: IV

#### Análisis clínico y radiográfico del vástago de cadera no cementado "CEMENTFREE"® de fabricación nacional. Resultados a corto plazo

#### RESUMEN

Introducción: La estabilidad del componente femoral y su resistencia al hundimiento son factores críticos para lograr una correcta osteointegración y el éxito clínico de la artroplastia total de cadera no cementada. Hay pocos estudios que evalúen los resultados con vástagos de fabricación nacional, aun los de corto y mediano plazo. El objetivo de este estudio fue realizar un análisis clínico y radiográfico de pacientes sometidos a un reemplazo total de cadera con implante de un componente femoral de fabricación nacional (CEMENTFREE®). Materiales y Métodos: Se llevó a cabo un estudio retrospectivo con pacientes sometidos a un reemplazo total de cadera con vástago CEMENTFREE®, entre enero de 2015 y agosto de 2020, a cargo del mismo cirujano y en la misma institución. Resultados: Se implantaron 46 vástagos sin cementación en 42 pacientes (rango etario: 60-81 años). El seguimiento promedio fue de 3 años (mín. 1 año, máx. 5 años). Aplicando el *Harris Hip Score* se observó una franca mejoría (promedio 47 en el preoperatorio y 93 después de la cirugía). La tasa de supervivencia fue del 100% a los 5 años. Conclusión: La artroplastia de cadera con el vástago CEMENTFREE® de fabricación nacional ha demostrado ser una opción comparable con otros vástagos importados, en cuanto a los resultados clínicos y radiográficos a corto plazo. Resta evaluar los resultados a mediano y largo plazo.

Palabras clave: Artroplastia; prótesis no cementada; fijación metafisaria; osteointegración. Nivel de Evidencia: IV

Received on December 31<sup>st</sup>, 2021. Accepted after evaluation on March 17<sup>th</sup>, 2022 • Dr. CARLOS A. VEGA • c\_vega78@hotmail.com (D) https://orcid.org/0000-0002-6104-5099

How to cite this article: Vega CA, Sued M, Moruno Cossio F, Balderrama Uriona G, Vergara F, Garavano E, Jimenez Rios W, Mazzeneth Contreras A. Clinical and Radiographic Analysis of the CEMENTFRE® Uncemented Hip Stem of National Manufacture. Short-Term Results. *Rev Asoc Argent Ortop Traumatol* 2022;87(3):316-324. https://doi.org/10.15417/issn.1852-7434.2022.87.3.1489

# **INTRODUCTION**

Total hip replacement is one of the most successful procedures in Orthopedics and Traumatology, with long-term prosthesis survival rates of 95% at 15 years.<sup>1</sup> In recent decades, numerous uncemented stems have been developed and used in clinical practice. Clinical success depends on several factors: surgical technique, implant design, characteristics of the prosthesis surface, prosthesis material, type of fixation and, of course, the patient.<sup>2</sup> In 2010, the National Administration of Drugs, Food and Medical Technology (ANMAT) approved the CEMENTFREE® stem, manufactured by the company IMECO S.A., and it began distribution in Argentina and South America that same year. In 2015, we began using the CEMENTFREE® stem at our institution. The objective of this study was to perform a clinical-radiographic analysis of patients undergoing total hip replacement with the CEMENTFREE® stem of national manufacture, evaluating functional and radiographic outcomes, implant survival, and possible postoperative complications.

#### **Materials and methods**

We retrospectively evaluated total hip replacements performed between January 2015 and August 2020. All patients were implanted with the IMECO S.A. CEMENTFREE® femoral stem (Figure 1).



Figure 1. IMECO S.A. CEMENTFREE® stem.

The inclusion criteria were: patients with a diagnosis of disabling hip osteoarthritis of any etiology, who received a CEMENTFREE® stem implant with Dorr A and B femur geometry,<sup>3</sup> regardless of age and sex.

Patients with a Dorr C index, patients with incomplete data recording that prevented adequate clinical and radiographic follow-up, and those with fractures were excluded.

In this series, all patients were evaluated by radiographs taken before surgery and in the immediate postoperative period, at 3, 6, and 12 months, and annually thereafter. Regarding the radiographic analysis, the "metaphyseal area" was considered to be Gruen zones 1, 2, 6 and 7, rough coating zones (Figure 2).<sup>4</sup>

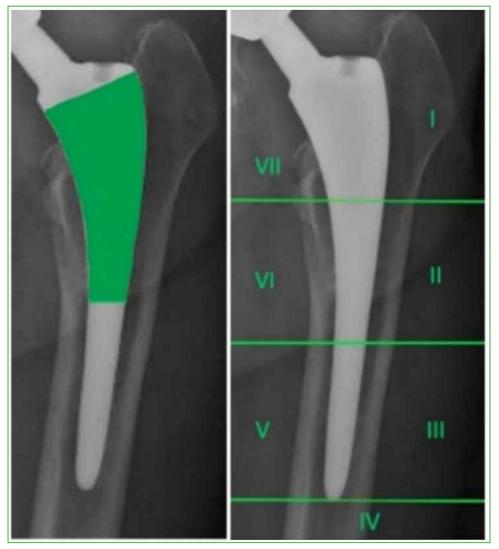

Figure 2. Rough coating areas

The variables that were considered in the analysis of the anteroposterior radiographs, according to Engh's criteria<sup>5</sup> were: 1) sinking of the femoral stem >2 mm. There are several ways to measure subsidence. Radiostereometric analysis is the most reliable, with a precision of 0.2 mm, but it requires prospective planning, the implantation of tantalum markers, and stereoradiographs,<sup>6</sup> so it is not appropriate for this series. We used the analog method with standard radiographs to determine subsidence; 2) appearance of radiolucent lines >1 mm in the areas where the rough surface of the implant is located (Gruen zones 1, 2, 6 and 7); 3) diaphyseal cortical hypertrophy: arbitrarily defined as cortical increase at the level of the femoral stem; 4) pedestal sign at the tip of the implant; 5) position of the stem: it was considered valgus if there was a lateral deviation >3°; varus, if there was >3° of medial deviation, or neutral.

All the patients were summoned within the aforementioned periods to record their evolution in the clinical records, from where data were collected, such as identity document, age, sex, address, telephone number, history, diagnosis, pre- and postoperative radiological status, date of surgery, implants used, and complications. All these data were processed in Excel spreadsheets for subsequent statistical analysis.

Two scales were used to assess the clinical outcome: the Harris Hip Score (HHS) and the WOMAC (Western Ontario and McMaster Universities Osteoarthritis Index).<sup>7,8</sup>

#### **Characteristics of the CEMENTFREE® stem**

# Implant description

It is a GR5 titanium alloy stem (Ti-6Al-4V) whose conical shape both in the anteroposterior and lateromedial directions determines the primary fixation in the metaphysis. At this same level, the stem has a rough titanium coating that ensures secondary fixation by osseointegration (on-growth).<sup>9,10</sup> The pore of the plasma spray cover has a diameter of between 200 and 400 µm, which allows correct osseointegration of the implant.<sup>11-14</sup> In addition to being distally straight and conical, it is rectangular in its proximal portion. According to the classification proposed by Stulberg<sup>15</sup>, the stem studied has a metaphyseal fixation. The design offers a radius of medial curvature in an attempt to provide congruence with the morphology of the proximal femur that adjusts to its anatomy, making it particularly more applicable in the femoral calcar area. The distal end is cylindrical, with a smooth and polished surface, to prevent contact and bone growth between the implant and the femoral canal. Therefore, radiolucency and reactive lines around the smooth distal portion do not indicate an absence of osseointegration. This stem offers two offset options: a) the standard 133° and b) the extended 128°, the taper is 12/14. It is available in seven sizes. The mechanical deformation and fatigue tests were carried out at the School of Engineering of *Universidad Nacional de La Plata*, according to IRAM 9422/4 regulations. The analysis of roughness and adherence of the rough coating was carried out at the *Instituto Nacional de Tecnología Industrial* (INTI).

#### **Surgical technique**

Pre-surgical planning was performed to determine the dimension of the components and the geometry of the proximal femur. All surgeries were performed by the same surgical team from the hip pathology unit, Orthopedics and Traumatology Service, *Hospital Central de San Isidro "Dr. Melchior A. Posse"*, *Buenos Aires, Argentina*. The surgeries were performed under spinal anesthesia, with a posterolateral mini-approach. Antibiotic prophylaxis was always indicated with cefazolin 1 g, intravenously, 30 min before the skin incision, in addition to tranexamic acid 1 g, intravenously, at the time of anesthetic induction, according to the protocol of our institution.

Oral dabigatran was prescribed for preventive anticoagulation for 30 days after surgery. 24 hours after the intervention, sitting and standing were indicated.

#### RESULTS

Seventy-eight patients underwent surgery with the CEMENTFREE® stem, and 42 of them met the inclusion criteria. An uncemented cup was implanted in 31 patients and a cemented cup in the remaining 11. In all cases, a highly cross-linked polyethylene friction couple and a cobalt-chrome head were used, with a head diameter of 28 and 32 mm, determined by the diameter of the cups, which were made of grade 5 titanium with porous plasma-sprayed coating, optionally with three screws. When cementation was necessary, intermediate viscosity cement was used.

The series consisted of 25 women and 17 men, with an average age of 72 years (range: 60-81). Four underwent bilateral two-stage replacement. The morphotype of the femoral canal was classified according to Dorr: 89% type A (37 patients) and 11% type B (5 patients) (Figure 3). The mean postoperative follow-up was three years (range: 1-5).

# **Clinical evaluation**

The functional outcomes were evaluated using the HHS and WOMAC, taking into account the preoperative period and the last control (Table 1). According to the HHS, the results were: excellent in one patient (2.5%), good in 40 (95%), fair in one (2.5%), and none were dissatisfied. The HHS changed, on average, from 47 (range: 28-74) before surgery to 93 (range: 71-97) after surgery. Regarding the WOMAC, the preoperative values indicated that 82% reported poor quality of life, but this value was modified and reached a satisfaction average of 99% after surgery.

	WOMAC	HHS	Preoperative period		Last follow-up visit	
			WOMAC	HHS	WOMAC	HHS
Excellent	≤15	70-80	0%	0%	99%	95%
Good	≤30	60-69	0%	0%	1%	2.5%
Fair	≤50	50-59	18%	14%	0%	2.5%
Poor	≤90	≤50	82%	86%	0%	0%

# Table 1. Functional scale

HHS = Harris Hip Score, WOMAC = Western Ontario and McMaster Universities Osteoarthritis Index.

# **Radiographic analysis**

The radiographic evaluation was carried out by an independent observer. The radiographs were compared and the analysis arose from the evaluation of the immediate postoperative radiograph and the last one recorded in an outpatient radiographic control available to the patient. Circumstantially, radiolucencies and calcar atrophy were recorded (zones 1 and 7, respectively). Since the radiolucencies found in zone 1 compromised <50%, they were not predictive of lack of osseointegration, according to Engh. Calcar atrophy was recorded in two patients, the development of which took place during the first two years. Implant subsidence of 3 mm was recorded in three patients. Despite this subsidence, the stem stabilized and osseointegrated correctly within the first three months. There was no implant fatigue, nor were there any cases of misalignment in the coronal plane (Table 2).

Radiographic signs	Number of cases	Time of appearance	
Radiolucency			
Zone 1	3	0	
Zone 2	0	0	
Zone 3	0	0	
Zone 4	0	0	
Zone 5	0	0	
Zone 6	0	0	
Zone 7	0	0	
Sinking >2mm	3	1 year	
Implant fatigue	0	0	
Calcar atrophy	2	2 years	
Component Orientation			
Varus	0	0	
Valgus	0	0	

#### Table 2. Radiographic signs

#### **Survival**

All implants remained with stable bone fixation. One stem was removed due to a late infection of the prosthesis. It should be noted that it was fully osseointegrated and bone growth could be observed macroscopically in the porous coating area. Stem revision for aseptic loosening as an endpoint had a 100% survival rate at 5 years in the Kaplan-Meier analysis (Figure 3).

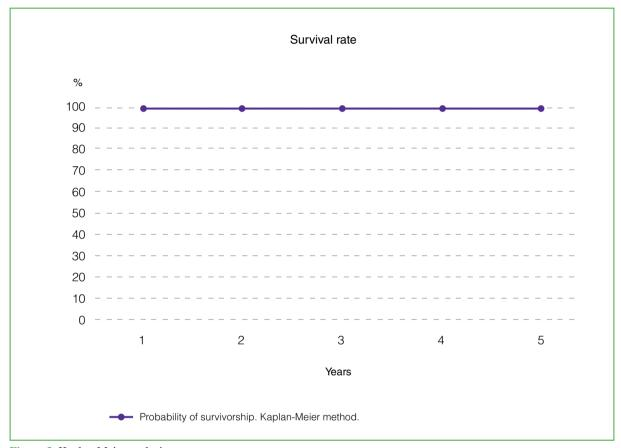

Figure 3. Kaplan-Meier analysis.

# **Complications**

Three complications related to the surgical technique were recorded, accounting for 6.52% of the patients. *Surgical site infection:* an infected patient who underwent two-stage revision surgery.

*Prosthesis dislocation:* one patient suffered an episode of dislocation five days after surgery due to excessive hip flexion; a closed reduction was achieved under radiographic guidance. After reduction, radiography and computed tomography images were evaluated, showing the orientation of the well-anteverted components within the Lewinnek safety zone.

*Neuropraxia:* one patient evolved with symptoms of sciatic nerve injury, possibly due to unintentional indirect compression with the instruments, which manifested with compromised knee flexion, as well as compromised extension, flexion, inversion, and eversion of the foot Knee extension remained normal. The neuropraxia completely reversed at seven months.

# DISCUSSION

Femoral stem failures may be due to various factors, among which the following stand out: design, mineral composition, manufacturing technique, modularity, and technique.<sup>16,17</sup> The clinical outcomes of our series are excellent and all stems were considered stable in the last radiographic control, despite the percentage of radiolucency in Gruen zone 1 that we found in our series, which could be due to the conical characteristic of the implant that causes it to be fixed distally in the metaphyseal zone, where the spot welds are observed in all cases. No stem suffered significant vertical subsidence that compromised its stability, or misalignment in the coronal plane (variation-valgization) after its implantation; the change in the initial position of the stem during the first two years after its implantation is associated with a higher rate of aseptic loosening, due to imperfect initial fixation.<sup>18</sup> It should be noted that, during revision for infection in one patient, we observed macroscopic evidence of a direct, structural and functional connection between the bone and the surface of the weight-bearing implant. Despite the infection, complete osseointegration was achieved. It was the only stem we had to remove. When we analyzed the implant's adaptation and canal filling according to femoral morphology,<sup>19</sup> we observed that there was complete contact between the entire surface of the implant and the bone in Dorr A femurs, and only metaphyseal contact in Dorr B femurs, which could be explained because the CEMENTFREE® stem is conical at the metaphyseal level and cylindrical at the distal portion and, in Dorr B cases, bicortical contact at the distal level is not always achieved. This did not represent a disadvantage given that the initial metaphyseal contact stabilized the implant and successfully achieved osseointegration. We adhere to the concept of Bochatey and Lopreite that every new implant entails a learning curve inherent in the adaptation process for its placement by the surgeon.<sup>20</sup> This series indicates an excellent success rate in the short term, since there were no intraoperative complications, such as calcar fracture. We attribute this advantage to the curvature of the implant on its medial side, which allows a more anatomical and convenient fit with the calcar femorale.<sup>21</sup> There are few published clinical studies on the shortterm survival of nationally manufactured implants. In international literature, the situation is similar. Steens et al. reported the clinical outcomes of an uncemented prosthesis with a 98% survival rate at six years of follow-up.<sup>22</sup> In the article by Santori et al. on the use of an uncemented prosthesis with a metaphyseal fixation stem, a survival rate of 96% was reported at eight years of follow-up.<sup>23</sup> Kim et al. reported survival rates of 100% in 144 patients, with a follow-up of 4.5 years. It is important to note that this follow-up is relatively short.<sup>24</sup> Few publications have studied and determined the survival of this or another domestically manufactured stem in Argentina. Therefore, it seems important to us to continue studying and analyzing the results obtained to date in the medium and long term, given that the rate of complications to date seems to be very similar to that of traditional stems, as can be seen from the study by Cornel.<sup>25</sup> As the short-term results of the CEMENTFREE® stem have been excellent, we consider it important to study the evolution of the series every five years, intending to evaluate the medium- and long-term results.

This study has two limitations: it is retrospective, which could produce an information bias. The number of patients is low and prevents an adequate statistical evaluation, there is no control group and the follow-up is short. These aspects, together with the need for a longer follow-up in order to evaluate long-term complications, could have given greater generality to the inferences obtained, as well as reliability to the estimation of the probability of duration of the implant in the face of complications or other relevant events. As for strengths, we can mention that all patients were operated on by the same surgical team, which guaranteed a correct evaluation in terms of surgical technique and results. It is also an original and unpublished work, since it is based on the study of an uncemented stem of national manufacture. To date, all publications are about imported stems.

# CONCLUSION

Hip arthroplasty with the CEMENTFREE® stem is an excellent short-term option for femoral hip replacement.

Conflict of interest: Dr. Carlos Vega: IMECO SA Consultant. The rest of the authors declare that they have no conflicts of interest.

M. Sued ORCID ID: <a href="https://orcid.org/0000-0002-1901-8302">https://orcid.org/0000-0002-1901-8302</a> F. Moruno Cossio ORCID ID: <a href="https://orcid.org/0000-0002-9522-4079">https://orcid.org/0000-0002-9522-4079</a> G. Balderrama Uriona ORCID ID: <a href="https://orcid.org/0000-0002-854-3907">https://orcid.org/0000-0002-8522-4079</a> G. Balderrama Uriona ORCID ID: <a href="https://orcid.org/0000-0002-854-3907">https://orcid.org/0000-0002-8522-4079</a> G. Balderrama Uriona ORCID ID: <a href="https://orcid.org/0000-0002-854-3907">https://orcid.org/0000-0002-854-3907</a> F. Vergara ORCID ID: <a href="https://orcid.org/0000-0003-3547-9640">https://orcid.org/0000-0002-854-3907</a> E. Garavano ORCID ID: <u>https://orcid.org/0000-0002-6216-4356</u> W. Jimenez Rios ORCID ID: <u>https://orcid.org/0000-0002-5095-9215</u>

A. Mazzeneth Contreras ORCID ID: https://orcid.org/0000-0003-3077-5889

# REFERENCES

- 1. Müller LA, Wenger N, Schramm M, Hohmann D, Forst R, Carl H-D. Seventeen-year survival of the cementless CLS Spotorno stem. *Arch Orthop Trauma Surg* 2010;130(2):269-75. https://doi.org/10.1007/s00402-009-0969-7
- Kelsey D, Goodman SB. Design of the femoral component for cementless hip replacement: the surgeon's perspective. Am J Orthop (Belle Mead NJ) 1997;26:407-12. PMID: 9193693
- Dorr LD, Faugere MC, Mackel AM, Gruen TA, Bognar B, Malluche HH. Structural and cellular assessment of bone quality of proximal femur. *Bone* 1993;14(3):231-42. https://doi.org/10.1016/8756-3282(93)90146-2
- 4. Engh CA, Glassman AH. Cementless revision of failed total hip replacement: An update. *Instruct Course Lect* 1991;40:189-200.
- Engh CA, Griffin WL, Marx CL. Cementless acetabular components. J Bone Joint Surg Br 1990;72:53-9. https://doi.org/10.1302/0301-620X.72B1.2298795
- 6. Kärrholm J, Herberts P, Hultmark P, Malchau H, Nivbrant B, Thanner J. Radiostereometry of hip prostheses: review of methodology and clinical results. *Clin Orthop Relat Res* 1997;(344):94-110. PMID: 937276
- Harris WH. Optimization of bone ingrowth for fixation of total hip replacements. In: Lin OCC, Chao EYS. *Perspectives on Biomaterials. Materials Science Monographs*, 34<sup>th</sup> ed. Amsterdam: Elsevier; 1986:321-32.
- 8. Harris WH. Traumatic arthritis of the hip after dislocation and acetabular fractures: treatment by mold arthroplasty. *J Bone Joint Surg Am* 1969;51:737-45. https://doi.org/10.1007/978-1-4471-5451-8\_3
- 9. Engh CA, Bobyn JD, Glassman AH. Porous-coated hip replacement: the factors governing bone in growth, stress shielding and clinical results. *J Bone Joint Surg Br* 1987;69:45-55. https://doi.org/10.1302/0301-620X.69B1.3818732
- Engh CA, Massin P, Suthers KE. Roentgenographic assessment of the biologic fixation of porous-surfaced femoral component. *Clin Orthop Relat Res* 1990;(257):107-28. PMID: 2199114
- 11. Singh M, Magrath AR, Maini PS. Changes in trabecular pattern of upper end of the femur as an index of osteoporosis. *J Bone Joint Surg Am* 1970;52(3):457-567. PMID: 5425640
- 12. Cameron HU, Pilliar R. The effect of movement on the bonding of porous metal to bone. *J Biomed Mater Res* 1973;7(4):301-11. https://doi.org/10.1002/jbm.820070404
- Persigan VA. Molecular forces governing tight contact between cellular surfaces and substrates. J. Prosth Dent 1983;49(6):838-46. https://doi.org/10.1016/0022-3913(83)90360-8
- Freeman MA, Plante-Bordeneuve P. Early migration and late aseptic failure of proximal femoral prostheses. J Bone Joint Surg Br 1994;76(3):432-8. https://doi.org/10.1302/0301-620X.76B3.8175848
- 15. McTighe T, Stulberg SD, Keppler L, Keggi J, Kennon RT, Brazil D, et al. A classification system for short stem uncemented THA. Poster #4. International Congress for Joint Reconstruction, 2012. Available at: http://www.jisrf.org/pdfs/a-classi\_cation-system-short-stem.pdf
- 16. Rodríguez Sammartino G. Fracturas del tallo femoral en artroplastia total de cadera híbrida. Reporte de dos casos clínicos evaluados con análisis de falla de materiales. *Revista ACARO* 2015;1(1). Available at: https://acarorevista.org.ar/joomla-pages-iii/categories-list/40-la-revista/ediciones-anteriores/abril-2015-vol-1-num-1/99-fracturas-del-tallo-femoral-en-artroplastia-total-de-cadera-hibrida-reporte-de-dos-casos-clinicos-evaluados-con-analisis-de-falla-de-materiales
- 17. Köksal A, Öner A, Çimen O, Aycan OE, Akgün H, Yapici F, et al. Femoral stem fractures after primary and revision hip replacements: A single-center experience. *Jt Dis Relat Surg* 2020;31(3):557-63. https://doi:10.5606/ehc.2020.76162
- 18. Simesen de Bielke H, Pérez Alamino L, Garabano G, Pesciallo CÁ, del Sel H, Lopreite FA. Comportamiento de los tallos no cementados recubiertos con hidroxiapatita colocados con alineación coronal inadecuada en la artroplastia primaria de cadera. Resultados del seguimiento a largo plazo. *Rev Asoc Argent Ortop Traumatol* 2021;86(4):455-62. https://doi.org/10.15417/issn.1852-7434.2021.86.4.1321
- Perea AO, Spesot P, García M, Arce J, García S, Munafó Ducia R. Análisis clínico-radiológico comparativo de tallos femorales no cementados planos de primera vs. segunda generación. *Rev Asoc Argent Ortop Traumatol* 2021;86(4):475-82. https://doi.org/10.15417/issn.1852-7434.2021.86.4.1337

- 20. Bochatey EJ, Lopreite FA. Resultados a corto plazo de la artroplastia total de cadera con tallos femorales de fijación metafisaria de segunda generación. *Rev Asoc Argent Ortop Traumatol* 2020;85(3):214-21. https://doi.org/10.15417/issn.1852-7434.2020.85.3.1021
- 21. Colacchio N, Robbins C, Aghazadeh M, Talmo C, Bono J. Total hip intraoperative femur fracture: does a tapered wedge design with a size specific medial curvature reduce the incidence of intraoperative femur fracture? J Arthroplasty 2017;32(10):31638. https://doi.org/10.1016/j.arth.2017.05.012
- 22. Steens W, Skripitz R, Schneeberger AG, Petzing I, Simon U, Goetze C. [Cementless femoral neck prosthesis CUTclinical and radiological results after 5 years]. Z Orthop Unfall 2010;148(4):413–9. https://doi.org/10.1055/s-0030-1250150 [In German]
- 23. Santori FS, Santori N. Mid-term results of a custom-made short proximal loading femoral component. *J Bone Joint Surg Br* 2010;92(9):1231-7. https://doi.org/10.1302/0301-620X.92B9.24605
- 24. Kim YH, Kim JS, Joo JH, Park JW. A prospective short-term outcome study of a short metaphyseal fitting total hip arthroplasty. *J Arthroplasty* 2012;27(1):88. https://doi.org/10.1016/j.arth.2011.02.008
- 25. Cornell CN, Ranawat CS. Survivorship analysis of total hip replacements. *J Bone Joint Surg Am* 1986;68(9):1430-7. PMID: 3782214